

ISSN: Print 1735-1065, Online: 2008-2711

# IRANIAN JOURNAL OF RADIOLOGY

Official Quarterly Journal of Iranian Society of Radiology

Number 38, Volume 10, Issue 2, June 2013



Iranian Society of  
Radiology



Tehran University of  
Medical Sciences

[www.IranJRadiol.com](http://www.IranJRadiol.com)

### Research Articles

- 51 Performance of Double Reading Mammography in an Iranian Population and Its Effect on Patient Outcome**

*Maryam Moradi, Kobra Ganji, Niloufar Teyfouri, Farzaneh Kolahdoozan*

- 56 Does Repeating CT-Guided Transthoracic Fine Needle Aspiration Increase Diagnostic Yield and Complication Rate? A Single Institution Experience**

*Esra Yazar, Funda Seçik, Pınar Yıldız*

- 61 The Cost-Utility Analysis of PET-Scan in Diagnosis and Treatment of Non-Small Cell Lung Carcinoma in Iran**

*Ali Akbari Sari, Hamid Ravaghi, Mohammadreza Mobinizadeh, Sima Sarvari*

- 68 Effectiveness of Puncture-Aspiration-Injection-Reaspiration in the Treatment of Hepatic Hydatid Cysts**

*Raman Rajesh, Dhiman S. Dalip, Jhobta Anupam, Azad Jaisiram*

- 74 Peripheral Osteoma of the Mandibular Notch: Report of a Case**

*Toshinori Iwai, Toshiharu Izumi, Junichi Baba, Jiro Maegawa, Kenji Mitsudo, Iwai Tohna*

### Case Reports

- 77 Solitary Osteochondroma of the Thoracic Spine with Compressive Myelopathy; A Rare Presentation**

*Payam Mehrian, MohammadAli Karimi, Shahram Kahkuee, Mehrdad Bakhshayeshkaram, Reza Ghasemikhah*

- 81 Successful Catheter-Directed Venous Thrombolysis in an Ankylosing Spondylitis Patient with Phlegmasia Cerulea Dolens**

*Hadi Rokni Yazdi, Nematollah Rostami, Homa Hakimian, Mehdi Mohammadifar, Mahsa Ghajarzadeh*

- 86 Benign Mediastinal Teratoma with Intrapulmonary and Bronchial Rupture Presenting with Recurrent Hemoptysis**

*Farheen Badar, Shagufta Yasmeen, Nishat Afroz, Nazoora Khan, Shah F. Azfar*

# CONTENTS

NUMBER 38, VOLUME 10, ISSUE 2, JUNE 2013

- 90 Colloid Carcinoma of the Extrahepatic Biliary Tract with Metastatic Lymphadenopathy Mimicking Cystic Neoplasm: A Case Report**

*Na Yeon Han, Beom Jin Park, Deuk Jae Sung, Min Ju Kim, Sung Bum Cho, Dong Sik Kim, Jeong Hyeon Lee*

- 94 Radiologic Findings in Cutis Laxa Syndrome and Unusual Association with Hypertrophic Pyloric Stenosis**

*Mehdi Alehossein, Masoud Pourgholami, Kamyar Kamrani, Mohammad Soltani, Afshin Yazdi, Payman Salamati*

## Brief Report

- 99 Breast Ductal Carcinoma in Situ: Morphologic and Kinetic MRI Findings**

*Mirjan M. Nadrljanski, Biljana B. Marković, Zorica Č. Milošević*

## Pictorial Essay

- 103 Appearance of Uterine Scar Due to Previous Cesarean Section on Hysterosalpingography: Various Shapes, Locations and Sizes**

*Firoozeh Ahmadi, Leila Torbati, Farnaz Akhbari, Gholam Shahrzad*

# IRANIAN JOURNAL OF RADIOLOGY



Kowsar accepts terms & conditions of



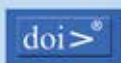

Address: Iranian Journal of Radiology Office, Medical Imaging Center, Imam Khomeini Hospital, Keshavarz Blvd., Tehran, Iran.

Tel: + 98 21 66581579 +98 21 66944041 Fax: + 98 21 66581578 Email: info@iranjradiol.com

## Indexing Sources

**International:** PubMed, Science Citation Index Expanded (SCIE), Web of Knowledge, Thomson Reuters (ISI), SCOPUS, EMBASE, CABI, EBSCO, Index Medicus for the WHO Eastern Mediterranean Region (IMEMR), Index Copernicus

**Local:** ISC, SID (Scientific Information Database), Iran Medex